

Save

Email

Send to

Display options 

Case Reports > J Korean Med Sci. 2021 Oct 18;36(40):e286. doi: 10.3346/jkms.2021.36.e286.

Myocarditis-induced Sudden Death after BNT162b2 mRNA COVID-19 Vaccination in Korea: Case Report Focusing on Histopathological Findings

Sangjoon Choi ¹, SangHan Lee ², Jeong-Wook Seo ³, Min-Ju Kim ³, Yo Han Jeon ¹, Ji Hyun Park ¹, Jong Kyu Lee ¹, Nam Seok Yeo ¹

Affiliations + expand

PMID: 34664804 PMCID: PMC8524235 DOI: 10.3346/jkms.2021.36.e286

Free PMC article

Abstract

We present autopsy findings of a 22-year-old man who developed chest pain 5 days after the first dose of the BNT162b2 mRNA vaccine and died 7 hours later. Histological examination of the heart revealed isolated atrial myocarditis, with neutrophil and histiocyte predominance.

FULL TEXT LINKS



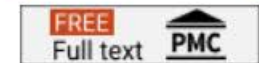

ACTIONS

 Cite

 Favorites

SHARE



PAGE NAVIGATION

 Title & authors