

Search


Advanced

User Guide

Save

Email

Send to

Display options 

Review > Korean J Radiol. 2021 Dec;22(12):1938-1945. doi: 10.3348/kjr.2021.0350.

Epub 2021 Oct 26.

# COVID-19 Vaccine-Related Axillary and Cervical Lymphadenopathy in Patients with Current or Prior Breast Cancer and Other Malignancies: Cross-Sectional Imaging Findings on MRI, CT, and PET-CT

Deanna L Lane <sup>1</sup>, Sattva S Neelapu <sup>2</sup>, Guofan Xu <sup>3</sup>, Olena Weaver <sup>4</sup>

Affiliations + expand

PMID: 34719892 PMCID: PMC8628159 DOI: 10.3348/kjr.2021.0350

Free PMC article

## Abstract

Breast radiologists are increasingly seeing patients with axillary adenopathy related to COVID-19

### FULL TEXT LINKS



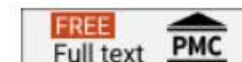

### ACTIONS

“ Cite

☆ Favorites

### SHARE



### PAGE NAVIGATION

← Title & authors