



Search

Advanced

User Guide

Save

Email

Send to

Display options

Review > Korean J Radiol. 2021 Dec;22(12):1938-1945. doi: 10.3348/kjr.2021.0350.

Epub 2021 Oct 26.

COVID-19 Vaccine-Related Axillary and Cervical Lymphadenopathy in Patients with Current or Prior Breast Cancer and Other Malignancies: Cross-Sectional Imaging Findings on MRI, CT, and PET-CT

Deanna L Lane¹, Sattva S Neelapu², Guofan Xu³, Olena Weaver⁴

Affiliations + expand

PMID: 34719892 PMCID: PMC8628159 DOI: 10.3348/kjr.2021.0350

Free PMC article

FULL TEXT LINKS



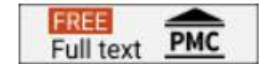

ACTIONS

Cite

Favorites

SHARE

