

Search

Advanced

User Guide

Save

Email


Send to

Display options 

> [Clin Nucl Med](#). 2021 Oct 1;46(10):814-819. doi: 10.1097/RLU.0000000000003800.

# COVID-19 Vaccination-Associated Lymphadenopathy on FDG PET/CT: Distinctive Features in Adenovirus-Vectored Vaccine

Muheon Shin <sup>1</sup>, Chae Young Hyun <sup>1</sup>, Yoon Ho Choi <sup>2</sup>, Joon Young Choi <sup>1</sup>, Kyung-Han Lee <sup>1</sup>, Young Seok Cho <sup>1</sup>

Affiliations  expand

PMID: 34115709 PMCID: [PMC8411598](#) DOI: [10.1097/RLU.0000000000003800](#)

[Free PMC article](#)

## Abstract

**Purpose:** This study investigated 18F-FDG PET/CT features of adenovirus-vectored vaccination against COVID-19 in healthy subjects.

### FULL TEXT LINKS



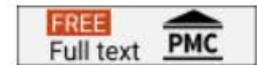

### ACTIONS

 Cite

 Favorites

### SHARE



### PAGE NAVIGATION