

Save

Email

Send to

Display options 

> [Ocul Immunol Inflamm.](#) 2021 Dec 1;1-3. doi: 10.1080/09273948.2021.2001540.

Online ahead of print.

# Acute Retinal Necrosis from Reactivation of Varicella Zoster Virus following BNT162b2 mRNA COVID-19 Vaccination

[Franklin Zheng](#)<sup>1</sup>, [Alex Willis](#)<sup>1</sup>, [Nancy Kunjukunju](#)<sup>1</sup>

Affiliations + expand

PMID: 34851795 DOI: [10.1080/09273948.2021.2001540](#)

## Abstract

**Purpose:** To report a case of acute retinal necrosis (ARN) due to varicella zoster virus (VZV) after COVID-19 vaccine administration.

**Design/methods:** Observational case report.

### FULL TEXT LINKS



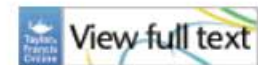

### ACTIONS

 Cite

 Favorites

### SHARE



### PAGE NAVIGATION

< Title & authors